



Case Report

Vibrio Cholerae Meningitis in A Neonate

Dr. Mohit Tyagi

Assistant Professor, Department of Paediatrics, Saraswathi Institute of Medical Sciences, Hapur

  OPEN ACCESS

Corresponding Author:

Dr. Mohit Tyagi

Assistant Professor, Department of
Paediatrics, Saraswathi Institute of
Medical Sciences, Hapur

Received: 16-06-2024

Accepted: 11-07-2024

Available online: 31-08-2024

Copyright © International Journal of
Medical and Pharmaceutical Research

ABSTRACT

Bacteraemia resulting due to vibrio cholera can lead to invasive disease such as septicemia and meningitis in the neonatal age group especially in immunosuppressed population. Vibrio cholera is known to cause diarrhoeal illness in adults and children but very rarely, it causes infection in neonates. We report a case of septicemia with meningitis due to vibrio cholera in a neonate at Saraswathi Institute of Medical Sciences, Hapur.

Keywords: *Vibrio cholerae, Neonatal septicemia, Neonatal meningitis, Bacteraemia, Immunosuppression.*

INTRODUCTION

Bacteraemia resulting due to vibrio cholera can lead to invasive disease such as septicemia and meningitis in the neonatal age group especially in immunosuppressed population. Vibrio cholera is known to cause diarrhoeal illness in adults and children but very rarely, it causes infection in neonates. We report a case of septicemia with meningitis due to vibrio cholera in a neonate at Saraswathi Institute of Medical Sciences, Hapur.

CASE REPORT:

A 28-days-old male neonate, born by lower segment caesarean section (LSCS) to a multigravida (G3P2L1A1) mother, was admitted at SIMS, Hapur. Baby weighed 2.9 kilogram(kg) at birth. There was no immediate post-natal complication. Baby was discharged home on day 3 of life and remained asymptomatic there after. On Day 28th of life, baby developed fever, for which baby received symptomatic treatment. On day 30th of life, baby had sudden onset of tonic convulsions. IV midazolam and one dose of IV Meropenam and vancomycin was given and referred to SIMS for further management. There was no history of diarrhoea and vomiting. On arrival at Emergency, baby was in status epilepticus. Baby was loaded with injection Phenobarbitone, stabilised and shifted to neonatal intensive care unit (NICU).

On initial examination, baby was afebrile (Temp- 37.0 ° C), heart rate was 180 beats per minute with respiratory rate was 46 breaths per minute and 92% saturation on oxygen by nasal prongs @ 2litres/min. Capillary refilling time was delayed (>4 sec) with cold extremities and poor peripheral pulsations. The anterior fontanel was bulging with increased tone in all four limbs with pin-point pupils, sluggishly reacting to light. The relevant blood investigations were sent. Clinical diagnosis of meningitis was made and baby was started on IV Meropenam, IV Vancomycin. The complete blood count revealed a normal white cell count (TLC- $8.8 \times 10^3/\text{mm}^3$) with thrombocytopenia ($1.19 \text{ lac}/\text{mm}^3$). C-reactive protein was positive (73.6). Blood culture was sterile. The cerebrospinal fluid (CSF) done showed leucocytosis (TLC- 240), protein level of 984 mg/dl with glucose of 17 mg/dl (corresponding to lab blood sugar was 69 mg/dl). After an incubation period of 24 hours, CSF culture yielded rod shaped gram negative bacteria, V. cholera. Slide agglutination tests were negative for O1 and O139 antigens. IV antibiotics were changed to Ciprofloxacin with Meropenam according to their sensitivity report. Rapid

Meningitis/encephalitis molecular array panel (Bio Fire Diagnostics, USA) was also done on CSF was negative. Stool and urine routine reports were also normal.

During the hospital course, baby's activity was poor with marked respiratory depression. Baby was electively ventilated and started on Dopamine infusion. The dopamine was tapered in next 48hrs and stopped as the blood pressure and other vital signs improved. Ultrasonography (USG) cranium done showed increased reflectivity of meninges in both hemispheres with no intracranial bleed. As baby continued to have tonic convulsions even after the full dose of phenobarbitone, levetiracetam was added. Despite adding levetiracetam convulsions continued and midazolam infusion started and titrated.

MRI Brain done on day 3 of admission, revealed bleed in bilateral frontal and thalamo-capsular region, intraventricular bleed with bright signal from splenium/genu of corpus callosum suggestive of acute demyelination. Repeat USG cranium done after 72 hours of hospital stay showed extensive bleed with cerebral oedema, so inj. Dexamethasone was also added. As baby developed signs of raised intracranial pressure, mannitol was started.

As baby continued to deteriorate, parents were counselled regarding guarded prognosis and poor neurological outcome. His parents opted to take the baby home, against medical advice (LAMA). Later baby died after few days.



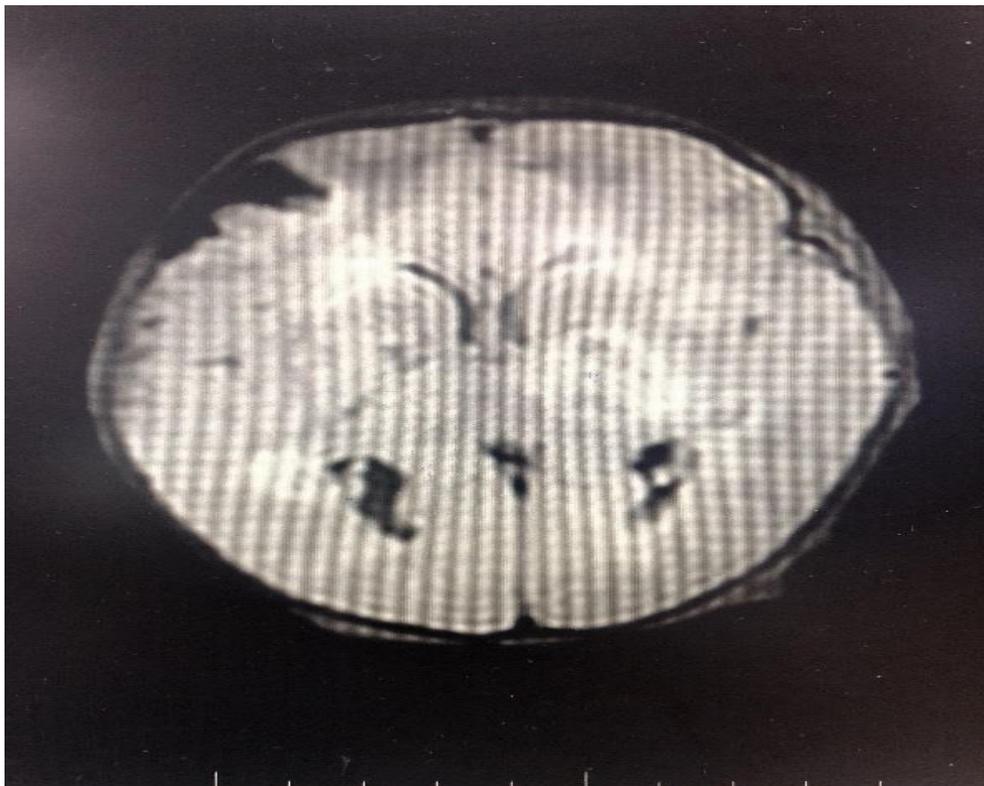

MRI Brain done, revealed bleed in bilateral frontal, bilateral thalamo capsular region and intraventricular bleed with bright signal from splenium/Genu of corpus callosum suggestive of acute demyelination

DISCUSSION

Septicaemia by *V. cholera* is a rare but life threatening condition, particularly in infants [1]. To the best of our knowledge, so far only 7 case reports of infants who developed septicaemia due to *V. Cholerae* (non-O1/non-O139 V). From these case reports we came to conclude that, *v. Cholerae* is associated with a very high rate of meningitis with poor prognosis. Four patients were died and three patients have survived with neurological sequelae.

Study	Region	Age	Gender	Underlying pathology/comorbidity	Suspected source	Clinical features	T/T	Outcome
Rubin et al, 1981	USA	3 weeks			Infant's bottle was kept in a container	Bacteraemia, Meningitis	Ampicillin, Gentamicin	Severely neurologically

					of live carbs			impaired at 6 months
Naidu et al, 1993	USA	6 weeks	M		Fish was cleaned in same sink, where baby bathed	Bacteraemia, Meningitis	Ampicillin, Gentamicin	Death
Ismail et al, 2017	Kuwait	60 hours	M	Premature baby, low birth weight	Mother consumed fish in week before delivery	Septicemia, Meningitis, Cerebral abscess, unilateral hydrocephalou s	Ampicillin, Cefotaxime	Discharged on Day 24 of life, as neurological examination was unremarkable but developed cardiorespiratory arrest and died.
Kerketta et al, 2002	India	10 days	M		Cow's milk	Septicemia, Meningitis	Ampicillin, Cefotaxime	Left against medical advice, condition improved
Hao et al, 2015	China	11 days	F		Contaminated food and Paraphernalia	Septecemia, Meningitis	Sulbenicillin, Metronidazole	Resolved with some neurological deficits
Sarwar et al, 2015	Pakistan	3 days	M	Very low birth weight	Goat's Milk	Bacteraemia	Metronidazole	Neurological deficits, Death after 15 days
Mirza Zain et al, 2018	Pakistan	2 months	M			Bacteremia, abdominal distension, B/l lamellar cataract, jaundice, hepatosplenomegaly	Cefotaxime, Amikacin	Death

Infection with *Vibrio cholerae* usually arise from water sources. In our case, we were not able to ascertain, the source of infection as he was delivered by caesarean section, so perinatal acquisition of organism from vaginal or faecal flora was unlikely. Since the baby was on top feeds/ bottle feeding, acquisition of *vibrio cholera* organism was most likely through contaminated water source. Interestingly diarrhoea was absent in all of the infants reported earlier cases and in our case too. *Vibrio cholerae* non O1 is widespread throughout India and can cause serious systemic disease in very young infants or neonates with underlying disease. Therefore, *vibrio cholera* should be considered in the differential diagnosis of bacteraemia and meningitis in neonates especially in the developed world where water source may be contaminated.

It is therefore imperative that early diagnosis be made and early intervention in the form of intravenous antibiotics should be started. Unlike their O1 and O139 counterparts, non O1 and non O139 *Vibrio cholera* do not produce the cholera toxin. They are hence termed as non-toxigenic [2]. The virulence factors for non-toxigenic *Vibrio cholera* have not yet been well established. Haemolysin, which would explain the invasive nature of these bacterium appears to be the most likely candidate in these serotypes [3]. Cytotoxic and haemolytic activity has been previously demonstrated in a Non-O1 strain causing bacteraemia in a patient [4]. It has also been postulated that the invasive nature of the bacteria can be attributed to a toxin named the zot toxin which functions by disabling the tight junctions between the epithelial cells of the intestine [5]. Infections in humans arise most commonly due to ingestion of contaminated water and raw or undercooked seafood. Foreign travel to endemic regions and contact of contaminated water with broken skin are also known risk factors. In infants, sterility of artificial feeds and cleanliness of bottles are highly recommended and reinforced by Kerketta et al [6]. In neonates, we may also consider perinatal infections from maternal faecal flora as well as low birth weight⁵ and prematurity

[7]. The source of infection in this case could not be ascertained though it is possible the child may have ingested polluted water. As reported previously the disease may present as fever, chills, lethargy, irritability and refusal to feed [8, 9]. Generalized convulsions have also been reported. It is important to note the absence of diarrhoeal disease in both, previous literature as well as this case report.

Antibiotics used in previous case reports, were combination of third generation cephalosporin, Piperacillin-Tazobactam, Fluoroquinolones and tetracycline's. Early diagnosis and timely antibiotic therapy with adequate duration of treatment may improve the prognosis. Out of 7 case reported cases, we found only 3 survived and these survived with significant neurological sequelae.

REFERENCES

1. Lan N, Nga T, Yen N, Dung L, Tuyen H, Campbell J et al. Two Cases of Bacteremia Caused by Nontoxigenic, Non-O1, Non-O139 *Vibrio cholerae* Isolates in Ho Chi Minh City, Vietnam. *J Clin Microbiol*. 2014; 52: 3819-21.
2. Yang C, Wang C, Lu P, Chen T, Chen Y, Huang M et al. Bullous cellulitis in cirrhotic patients — a rare but life-threatening infection caused by non-O1, non-O139 *Vibrio cholerae* bacteraemia. *J Med Microbiol*. 2011; 60: 861-2.
3. Albuquerque A, Cardoso H, Pinheiro D, Macedo G. *Vibrio cholerae* non-O1 and non-O139 bacteremia in a non-traveler Portuguese cirrhotic patient: First case report. *Gastroenterol Hepatol*. 2013; 36: 309-10.
4. Namdari H, Klaips C, Hughes J. A Cytotoxin-Producing Strain of *Vibrio cholerae* Non-O1, Non-O139 as a Cause of Cholera and Bacteraemia after Consumption of Raw Clams. *J Clin Microbiol*. 2000; 38: 3518-9.
5. Sarwar S, Hannan A, Sultana Q, Saleem S, Sohail M, Arshad M et al. Non-O1 *Vibrio cholerae* bacteraemia in an infant, first case report from Pakistan. *J Infect Dev Ctries*. 2016; 10: 188-9.
6. Kerketta J, Paul A, Kirubakaran C, Jesudason M, Moses P. Non-O1 *Vibrio cholerae* septicemia and meningitis in a neonate. *Indian J Pediatr*. 2002; 69: 909-10.
7. Ismail E, Shafik M, Al-Mutairi G. A Case of Non-O:1 *Vibrio cholerae* Septicemia with Meningitis, Cerebral Abscess and Unilateral Hydrocephalus in a Preterm Baby. *Euro J Clin Microbiol Infect Dis*. 2001; 20: 598-600.
8. Naidu L, Bakerman P, Saubolle M, Lewis K. *VIBRIO CHOLERAe* non-O: 1 meningitis in an infant. *Pediatr Infect Dis J*. 1993; 12: 879-81.
9. Mirza Zain Baig, Umme Hani Abdullah, Yusra Shafquat, Khadija Nuzhat Humayun,
10. Non O1, non O139 *Vibrio cholerae* bacteraemia in an infant, *JPMA*. 2018; vol-68, issue-4